# **Case Report**

# Giant soft fibroma located in the vulva: a case report

# Fibroma mole gigante de localização vulvar: relato de caso

**Keywords:** fibroma; neoplasms, fibrous tissue; vulvar diseases; vulvar neoplasms.

#### **Authors:**

Lauro Lourival Lopes Filho¹ Ione Maria Ribeiro Soares Lopes² Edson Santos Ferreira Filho³ Theodoro Ribeiro Gonçalves Neto⁴ Lauro Rodolpho Soares Lopes⁵

- PhD in Dermatology from the Universidade Federal de São Paulo (UNI FESP) - São Paulo (SP), Brazil; Associate Professor of Dermatology, Universidade Federal do Piauí (UFPI) – Teresina (PI), Brazil
- PhD in Gynecology candidate at UNIFESP; MSc in Health Sciences, UFPI; Assistant Instructor of Gynecology UFPI
- Instructor of Gynecology, UFPI
  Undergraduate Medical Student, UFPI
  MSc in Health Sciences candidate at UFPI;

Dermatology Resident Physician, Santa Casa de Misericórdia de São Paulo – São

# **RESUMO** É apre

**ABSTRACT** 

 $\acute{E}$  apresentado caso de fibroma mole na vulva de tamanho e evolução incomuns em uma mulher na pós-menopausa.

This article describes the case of a soft fibroma of unusual size and development located

Palavras-chaves: fibroma; neoplasias de tecido fibroso; doenças da vulva; neoplasias vulvares.

### Correspondence:

Paulo (SP), Brazil.

Profa. Ione Maria Ribeiro Soares Lopes Centro de Ciências da Saúde (CCS/UFPI) Avenida Frei Serafim, 2280 – Centro 64001-020 - Teresina – Piauí E-mail: IIIf@uol.com.br

Received on: 12 February 2012 Approved on: 9 May 2012

This study was carried out at the Universidade Federal do Piauí (UFPI) – Teresina (PI), Brazil.

Conflict of interest: None Financial support: None

#### **INTRODUCTION**

in the vulva of a post-menopausal woman.

A wide variety of tumors, many of them malignant, occur in the vulva. ¹ Soft fibromas are connective-tissue benign tumors that have multiple synonyms (naevus molluscum, acrochordon, Templeton skin tag, and fibroepithelial polyp). They occur more frequently in the eyelids, neck, axillae, submammary regions, and inguino-crural folds, and are unusual in the vulva. ² In rare cases they are malignant, with varying growth rates (from slow and steady over the years to fast). Malignant fibromas rarely reach large dimensions, with an estimated occurrence frequency between 1/9,000 and 1/23,000 in gynecological patients, when malignancy generation is always considered. ³

Soft fibromas are described as pedunculated tumors due to an elongation in their conjunctive tissue, especially in superficial tumors. When located in the vulva, they occur more often in the *labia majora* and less frequently in *the labia minora*, clitoris, vestibule, and posterior commissure. In tumors of long clinical duration, ulcerations with superficial bleeding, often due to repeated trauma, are often observed. <sup>3</sup>

Giant fibroma 201

The case of a vulvar soft fibroma on the left *labium majus*, with a development of more than 20 years and uncommon dimensions, is described in this case report.

#### **CASE REPORT**

A 73-year-old mulatto female patient, who is married, reported a tumor that had been progressively developing for 20 years. Initially asymptomatic, it had progressed with discomfort in previous months, causing difficulty in walking due to the weight of the tumor. There were also areas of ulceration and bleeding. During the gynecological examination, a massive tumor with a long pedicle, torus-like contours, and an elastic consistency was revealed. The pedicle had great dimensions and was located in the upper left *labium majus*, extending down to the knee in its distal portion (Figure 1). The internal genitalia did not present abnormalities. The patient underwent the extirpation of the lesion (Figures 2 A, B, and C). At the macroscopic examination, the tumor presented as polypoid and had a grayish-brown color, with a firm consistency. It was 28 cm long and measured 13 cm x 10 cm in its distal portion, and weighed

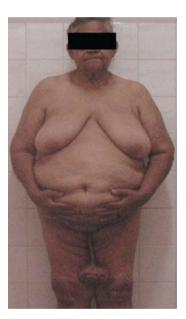

**Figure 1:** Massive pedunculated tumor originating in the vulva of a 73-year-old female patient

985 g. The hematoxylin-eosin based histology revealed a benign neoplasia comprised of a proliferation of loose connective tissue covered by keratinized squamous epithelium, without atypias — which was consistent with a soft fibroma diagnosis (Figure 3). The reassessment after one week showed complete healing without complications.

#### DISCUSSION

Soft fibromas of the vulva develop from mesenchymal tissue - most frequently in the external genitalia's dermal connective tissue. They may also originate in the conjunctive tissue of the extraperitoneal portion of the round ligament or in the pelvis' subperitoneal ligament. 4 The rarity of these tumors prevents a more detailed understanding of their morphological and epidemiological characteristics, with only short descriptive texts and citations in the literature regarding their gynecology or pathology. 4,5,6 This type of tumor has a peak incidence at 20-40 years old and is rare in children, breastfeeding and pregnant women, and elderly patients. While it is uncommon for such tumors to exceed 8 cm in length, this case refers to a 73-yearold woman affected by a 13 cm-long soft fibroma. 7 Its long course (20 years) is quite unusual compared to other cases found in the literature, which describe 2-7 years of development; cases of ulceration are even rarer. 8

A tumor begins as a small sessile nodule and becomes pediculated during the course of its growth. Pediculated cases are most commonly seen in tumors that originate from the connective tissue around the vulva, often from the *labia majora*. Conversely, when originating from the round ligament's inguinal portion, they tend to grow towards the abdominal wall, while those originating in the pelvis' subperitoneal ligament are usually multiple, despite having pedicles originating in the same point. <sup>9</sup>

Fibromas are usually asymptomatic in the beginning, however they develop symptoms resulting from their size (when they reach great dimensions) and from their main complication – the superficial ulceration. Differential diagnose is carried out against lipoma, inguinal hernia, vulvovaginal cyst, and other benign tumors of the vulva. 9,10

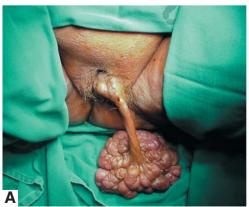

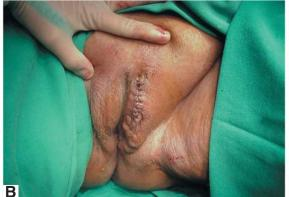

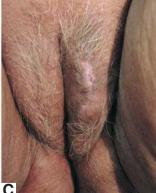

Figure 2: Photographic record of the pre-operative (A) and immediate post-operative (B) periods, and one week after surgery (C)

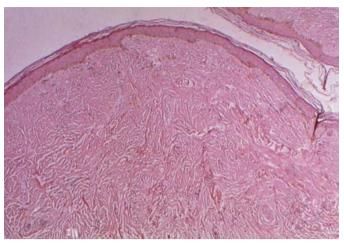

**Figure 3:** Proliferation of loose conjunctive tissue covered by a keratinized squamous epithelium without atypia (HE, 100x)

According to the histological variants, fibromas of the vulva can be classified as either pure or mixed. The pure form may be hard or soft. The pure - hard variant presents fibrous and hard conjunctive tissue, with a white or pink hue, and a lobulated and well-differentiated appearance. Disorganized conjunctive bundles, entangled in all directions, can be observed under a microscope. The microscopic view of the pure variant also presents a soft and loose consistency, with conjunctive fibers intertwining with a seromucous substance. In the mixed variant, the conjunctive tissue is combined with other tissues, such as fat and muscle; they primarily originate in the extraperitoneal portion of the round ligament. <sup>4</sup>

Giant soft fibromas of the vulva are benign tumors that in some cases, due to their macroscopic appearance, can lead to a mistaken diagnosis of malignancy. •

## **REFERENCES**

- Leonard VN. Fibroids tumors of the vulva. Johns Hopkins Hosp Bull. 1917:28:373.
- Cabrera HN. Nevos del tejido conectivo. In: Cabrera H, García S, editors. Nevos. Buenos Aires: Actualizaciones Médicas SRL; 1998. p. 123-6.
- Hernandes VMV. Fibroma de vulva. Reporte de un caso. Revista de Enfermedades del Tracto Genital Inferior. 2007;1(1):23-6.
- Roberto Netto A, Focchi GRA, Ribalta JCL, Giannotti Filho O, Focchi J, Baracat EC. Fibroma de Vulva (Molluscum Pendulum): Relato de Caso. Rev Bras Ginecol Obstet. 2001;23(3):187-90.
- Zambrano O, Kizer S, Fernández S, González U, Tumor de vulva y embarazo. Presentación de un caso. Rev Obstet Ginecol Venezuela. 1984; 44:45-7.
- Scully RE, Bonfiglio TA, Kurman RJ, Silverberg SG, Wilkinson EJ. Histological typing of female genital tract tumours. 2nd ed. Berlin: Springer-Verlag; 1994.
- Isoda H, Kurokawa H, Kuroda M, Asakura T, Akai M, Sawada S, et al. Fibroma of the vulva. Comput Med Imaging Graph. 2002;26(2):139-42.
- Chen DC, Chen CH, Su HY, Yu CP, Chu TY. Huge pedunculated fibroma of the vulva. Acta Obstet Gynecol Scand. 2004;83(11):1091-2.
- Lima Filho OA. Fibroma of the vulva: molluscum pendulum. Rev Gynecol Obstet. 1952;46(4):287-96.
- Rodrigues JB. Sobre dois casos de fibroma de vulva (molluscum pendulum). Rev Ginecol Obstet. 1964;114:105-8.