

# Surgical & Cosmetic Dermatology



www.surgicalcosmetic.org.br/

## Cutaneous diffuse large B-cell lymphoma, leg type - a typical case

Linfoma cutâneo difuso de grandes células B, tipo perna: sobre um caso típico

DOI: http://www.dx.doi.org/10.5935/scd1984-8773.2022140065

#### **ABSTRACT**

Cutaneous diffuse large B-cell lymphoma, leg type, is a rare, aggressive, and poorly prognostic neoplasm. It corresponds to 10-20% of cutaneous B-cell lymphomas and mainly affects the lower limbs of older women. We report the case of an 81-year-old woman with painful, fast-growing nodules and tumors in her left leg. Histopathological and immunohistochemical findings, associated with the absence of extra-cutaneous involvement during staging, concluded the diagnosis of cutaneous diffuse large B-cell lymphoma, leg type. The rarity of this limphoma, its typical clinic and epidemiology, and the excellent response to treatment motivated this report.

**Keywords:** Immunohistochemistry; Diffuse; Lymphoma non Hodgkin; Lymphoma large B-cell, Neoplasms; Therapeutics

#### **RESUMO**

O linfoma cutâneo difuso de grandes células B, tipo perna, compreende uma neoplasia rara, agressiva e de mau prognóstico. Corresponde a 10-20% dos linfomas cutâneos de células B e afeta principalmente membros inferiores de mulheres idosas. Relatamos o caso de mulher de 81 anos, com nódulos e tumorações dolorosos, de crescimento rápido em perna esquerda. Os achados histopatológicos e a imuno-histoquímica, associados à ausência de comprometimento extracutâneo no estadiamento, concluíram o diagnóstico de linfoma cutâneo difuso de grandes células B, tipo perna. A raridade, a clínica e a epidemiologia típicas e a excelente resposta ao tratamento motivaram este relato.

Palavras-chave: Imuno-histoquímica; Linfoma difuso de grandes células B; Linfoma não Hodgkin; Neoplasias; Terapêutica

### Case report

#### **Authors:**

Flávia Regina Ferreira <sup>1,2</sup> Mariana Oliveira Fernandes <sup>1</sup> Marina Thereza Fogo Pereira <sup>1</sup> Fernanda da Rocha Goncalves <sup>3</sup>

- Hospital Municipal Universitário de Taubaté, Dermatology Service, Taubaté (SP), Brazil.
- Universidade de Taubaté,
   Dermatology, Taubaté (SP) Brazil.
   Hospital do Servidor Público
- <sup>3</sup> Hospital do Servidor Público Estadual, Pathology, São Paulo (SP), Brazil.

#### Correspondence:

Flávia Regina Ferreira Email: dermagica@uol.com.br

Financial support: None.
Conflict of interest: None.

**Submitted on:** 24/06/2021 **Approved on:** 18/08/2021

#### How to cite this article:

Ferreira FR, Fernandes MO, Pereira MTF, Gonçalves FR. Cutaneous diffuse large B-cell lymphoma, leg type – a typical case. Surg Cosmet Dermatol. 2022;14:e20220065.



#### INTRODUCTION

Primary cutaneous lymphomas are defined as a heterogeneous group of lymphoproliferative malignancies that affect the skin, with no evidence of extracutaneous involvement at the time of diagnosis.<sup>1</sup>

Cutaneous B-cell lymphomas (CBCL) account for 20% to 25% of all primary cutaneous lymphomas and are more common in women.<sup>1,2</sup>

According to clinical, histopathological, immunohistochemical, and molecular criteria, CBCLs are classified by the World Health Organization-European Organization for Research and Treatment of Cancer (WHO-EORTC) - 2018, as centrofollicular and diffuse large B cells, leg type; the latter represents only 4% of all cutaneous lymphomas.<sup>1</sup>

The rarity of this type of lymphoma, its typical clinic and epidemiology, and the excellent response obtained to treatment motivated this report.

#### **CASE REPORT**

A Caucasian, 81-year-old woman came to the Dermatology Outpatient Clinic complaining of fast-growing "lumps" on her left leg, with one-month evolution. Dermatological examination revealed vegetating nodules and tumors, with an erythematous-yellow fibrinoid surface and the presence of blackened crusts (Figure 1). There was no lymph node enlargement or visceromegaly. The lesions were painful, and the patient denied any systemic symptoms. She mentioned previous trauma as a triggering factor. Also, she had peripheral venous insufficiency and type II diabetes mellitus as comorbidities. The hypotheses put

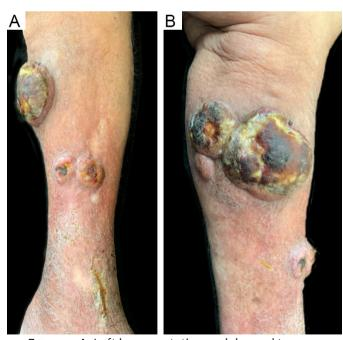

FIGURE 1: A: Left leg: vegetating nodules and tumors, sometimes covered by a blackened crust. B: Greater detail: medial face

forward were squamous cell carcinoma, amelanotic melanoma, cutaneous metastases, and cutaneous lymphoma. Incisional biopsies were performed in two points. The histopathological study showed ulcerated epidermis with areas of necrosis and the presence of dense and diffuse lymphocytic infiltrate consisting of large cells in the superficial and deep dermis, sometimes with nuclei with irregular contours and abundant mitotic figures (Figure 2). The immunohistochemical panel was positive for Bcl-2, CD20, and MUM1 (Figure 3) and negative for CD3, CD10, and cyclin D1 (Figure 4), concluding a B-cell non-

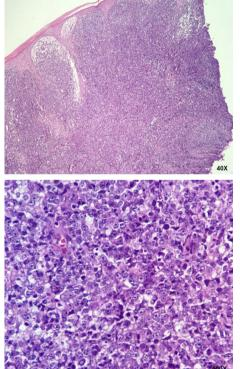

FIGURE 2: Superficial and deep dermis with presence of dense diffuse lymphocytic infiltrate of large cells, sometimes with irregularly contoured nuclei, and abundant mitotic figures (Hematoxylin & Eosin 40x, 400x)

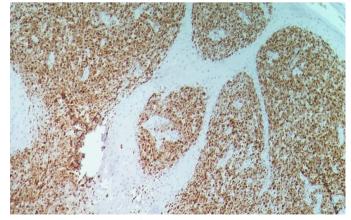

FIGURE 3: Immunohistochemistry: MUM-1 positive

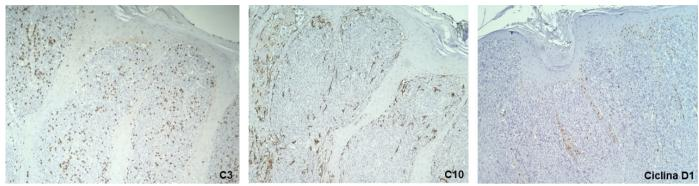

FIGURE 4: Immunohistochemistry: CD3, CD10, and cyclin D1 negative

Hodgkin lymphoma diagnosis. Bcl-6 was not performed. The proliferative index by Ki-67 was 90%, and C-MYC was positive in about 30% of the cells (Figure 5).

The patient was referred to the Hebe Camargo Cancer-Fighting Network, where she was staged and diagnosed with diffuse cutaneous large B-cell lymphoma, leg type, T2bN0M0 (Table 1).

We instituted therapy with R-CHOP regimen (rituximab, cyclophosphamide, doxorubicin, vincristine, and prednisone) and scheduled surgical intervention, which was not performed due to the excellent evolution of the patient (Figure 6). Currently, the patient has only dyschromic cicatricial areas and is under joint follow-up with Dermatology and Oncology.

#### **DISCUSSION**

Diffuse cutaneous large B-cell lymphoma, leg type, comprises a rare, aggressive neoplasm with a poor prognosis. <sup>1,3</sup>

It corresponds to 10-20% of CBCLs and has a 5-year survival rate of 50%. 1,3,4 It mainly affects women of advanced age (70-82 years). 1,3,5 Clinically, it manifests as nodular, infiltrative, single, or multiple lesions, which may be located in different sites (lower limbs are the most common). It also presents a rapid pro-



**FIGURE 5:** Immunohistochemistry: C-MYC positive in 30% of cells

gression, agreeing with what was observed in this case. Phlogistic signs and pruritus may be present.<sup>1,3</sup>

The development of extracutaneous lesions is common, especially among patients who have involvement in the lower limbs, with bone marrow, lymph nodes, and central nervous system is the most affected sites. 1,5,6

TABLE 1: Tumor classification according to the EORTC/ISCL for primary cutaneous lymphomas other than mycosis fungoides and Sézary syndrome

rangolaes and seedly syndrome	
Tumor	
T1	Only a skin lesion:
	T1a. The lesion size is up to 5 cm in diameter
	T1b. The lesion size is greater than 5 cm in diameter
Т2	Two or more skin lesions. They can be in a single region of the body or nearby region:
	T2a. All skin lesions can be placed within a 15 cm diameter circle
	T2b. The circle needed to round all lesions is between 15 and 30 cm in diameter
	T2c. The circle needed to round all skin lesions is greater than 30 cm in diameter
Т3	Skin lesions in different regions of the body or at least three different regions:
	T3a. Many injuries involving two regions of the body, distant from each other
	T3b. Many injuries involving three or more regions of the body.

Source: American Cancer Society

EORTC/ISCL: European Organization for Research and Treatment of Cancer/ International Society for Cutaneous Lymphomas

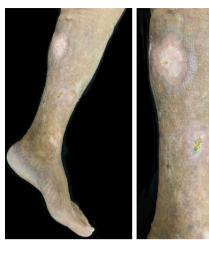

FIGURE 6: Scar dyschromic areas after chemotherapy with R-CHOP regimen

The diagnosis is made by clinical, histopathological, and immunohistochemical findings.<sup>1,2</sup>

In histopathology, it is characterized by a dense infiltrate of large cells in the dermis and subcutaneous tissue, separated from the epidermis by a narrow band of collagen called the grenz zone (not observed in the present case). <sup>2,5</sup> Often, this infiltrate tends to be more intense in the deep dermis, called a "bottom-heavy pattern".<sup>2</sup>

The positivity of the markers Bcl-2, Bcl-6, MUM1, and FOXP1 is characteristic of this type of lymphoma.<sup>1,5</sup> The positivity of C-MYC seems to be related to a worse prognosis.<sup>7,8</sup> Other indicators of poor prognosis include lower limb location, multiple injuries, and age over 75 years.<sup>6</sup>

The treatment of the more aggressive types of CBCL, mainly the leg type, includes chemotherapy with a CHOP regimen (cyclophosphamide, doxorubicin, vincristine, and prednisone). The association of rituximab (R-CHOP) may lead to better results, as observed in this patient, and increased survival. <sup>1,2,9</sup> Surgical excision and radiotherapy are among the first-line therapies for solitary lesions. However, due to the high recurrence rates, more recently, the literature recommends treating even solitary and localized lesions with the R-CHOP regimen in the first line, followed by radiotherapy with a safety margin and/or surgery as adjuvant therapies. <sup>9</sup>

Considering the rapid growth, the high proliferative index, and the reserved prognosis of diffuse cutaneous large B-cell lymphoma, leg type, we emphasize the importance of knowing its multiple clinical manifestations, especially its classic form in the lower limb, which allows the early diagnosis and adequate treatment, positively impacting patient survival.

#### **REFERENCES:**

- Sousa NA, Buffara MO, Maia RL, Pessoa AS, Cassia FF, Brotas AM. Linfoma cutâneo primário de grandes células B. Revista SPDV. 2020;78(1):61-5.
- Verde ASSL, Marques MVL, Jardim ACM, Damasceno JA, Soares IC. Linfoma cutâneo difuso de grandes células B, tipo perna: relato de caso. J Bras Patol Med Lab. 2021;57:1-5.
- Rivitti EA. Dermatologia de Sampaio e Rivitti. São Paulo: Artes Médicas;
   2018. p. 1282-83.
- Senff NJ, Hoefnagel JJ, Jansen PM, Vermeer MH, van Baarlen J, Blokx WA, et al. Reclassification of 300 primary cutaneous B-Cell lymphomas according to the new WHO-EORTC classification for cutaneous lymphomas: comparison with previous classifications and identification of prognostic markers. J Clin Oncol. 2007;25(12):1581-7.
- Hristov AC. Primary cutaneous diffuse large B-cell lymphoma, leg type: diagnostic considerations. Arch Pathol Lab Med. 2012;136(8):876-81.
- Goyal A, LeBlanc RE, Carter JB. Cutaneous B-Cell Lymphoma. Hematol Oncol Clin North Am. 2019;33(1):149-61.
- Valera A, López-Guillermo A, Cardesa-Salzmann T, Climent F, González-Barca E, Mercadal S, et al. MYC protein expression and genetic alterations have prognostic impact in patients with diffuse large B-cell lymphoma treated with immunochemotherapy. Haematologica. 2013;98(10):1554-62.
- Zhou K, Xu D, Cao Y, Wang J, Yang Y, Huang M. C-MYC aberrations as prognostic factors in diffuse large B-cell lymphoma: a meta-analysis of epidemiological studies. PloS one. 2014;9(4):e95020.
- Lang CCV, Ramelyte E, Dummer R. Innovative therapeutic approaches in primary cutaneous B-Cell lymphoma. Front Oncol. 2020;10:1163.

#### **AUTHORS' CONTRIBUTION:**

Flávia Regina Ferreira D ORCID 0000 0001 5679 4282

Approval of the final version of the manuscript; preparation and writing of the manuscript; active participation in research orientation; intellectual participation in propaedeutic and/or therapeutic conduct of studied cases; critical literature review; critical revision of the manuscript.

Mariana Oliveira Fernandes D ORCID 0000 0002 3134 7096

Approval of the final version of the manuscript; preparation and writing of the manuscript; critical literature review; critical revision of the manuscript.

Marina Thereza Fogo Pereira DORCID 0000 0002 3185 4653

Approval of the final version of the manuscript; intellectual participation in propaedeutic and/or therapeutic conduct of studied cases.

Fernanda da Rocha Gonçalves D ORCID 0000 0003 2933 2845

Intellectual participation in propaedeutic and/or therapeutic conduct of studied cases.