

# Surgical & Cosmetic Dermatology



www.surgicalcosmetic.org.br/

## Rosettes in cutaneous angiosarcoma: a new dermoscopic clue

Rosetas em angiossarcoma cutâneo: uma nova pista dermatoscópica

DOI: http://www.dx.doi.org/10.5935/scd1984-8773.20221400136

#### **ABSTRACT**

Cutaneous angiosarcoma is a rare cancer with a poor prognosis that affects mainly elderly men. It is related to chronic exposure to sunlight, chronic lymphedema, and procedures using radiation. We report a case of a 62-year-old man with a progressively growing violaceous tumor in the left temporal region. Dermoscopy showed erythematous areas of different shades, pseudo-follicular openings structures, and rosettes. The biopsy and the immunohistochemical study confirmed the diagnosis of cutaneous angiosarcoma. The patient is currently undergoing chemotherapy treatment in the oncology service with significant improvement of the lesion.

Keywords: Dermoscopy; Hemangiosarcoma; Skin neoplasms

#### **RESUMO**

O angiossarcoma cutâneo é um câncer raro, de mau prognóstico, que acomete principalmente idosos do sexo masculino. Está relacionado à exposição solar crônica, linfedema crônico e procedimentos com uso de radiação. Relatamos o caso de um homem de 62 anos com presença de tumoração violácea de crescimento progressivo na região temporal esquerda. A dermatoscopia demonstrou áreas eritematosas de diferentes tons, estruturas semelhantes à pseudo-aberturas foliculares e rosetas. A biópsia e a análise imunohistoquímica confirmaram o diagnóstico de angiossarcoma cutâneo. O paciente atualmente está em tratamento quimioterápico no serviço de oncologia com melhora significativa da lesão.

Palavras-chave: Dermoscopia; Hemangiossarcoma; Neoplasias cutâneas

### **Case report**

#### **Authors:**

Larissa Daniele Machado Góes<sup>1</sup> José Genival Alves de Macedo Júnior<sup>2</sup>

Manoel Benjamim de Almeida Barbosa<sup>3</sup>

Tayenne da Silva Gomes<sup>4</sup> Lisandro Ferreira Lopes<sup>4</sup>

- Reference Center for Tropical Diseases of Amapá, Oncology Department, Macapá (AP), Brazil.
- Federal University of Amapá, Medicine Department, Macapá (AP), Brazil.
- <sup>3</sup> Oncology Center of the State of Amapá, Oncology Department, Macapá (AP), Brazil.
- Diagnóstika Surgical Pathology and Cytology, Pathology Service, São Paulo (SP), Brazil.

#### Correspondence:

Larissa Daniele Machado Góes Email: larissadaniele55@gmail.com

Financial support: None Conflict of interest: None

**Submitted on:** 20/02/2022 **Approved on:** 12/05/2022

#### How to cite this article:

Góes LDM, Macedo Júnior JGA, Barbosa MBA, Gomes TS, Lopes LF. Rosettes in cutaneous angiosarcoma: a new dermoscopic clue. Surg Cosmet Dermatol. 2022;14:e20220136.



#### INTRODUCTION

Cutaneous angiosarcoma (CA) is a rare aggressive malignant vascular tumor with a poor prognosis, representing about 1.6% of soft tissue sarcomas. According to its origin, it can be classified into cutaneous angiosarcoma associated with chronic lymphedema (Stewart-Treves syndrome), radiation-induced cutaneous angiosarcoma, and cutaneous angiosarcoma of the head and neck. Cutaneous angiosarcoma can develop in various body regions, such as the breast, face, scalp, and limbs. However, more than half of all cases occur in the head and neck, especially on the scalp. The disease more frequently affects men over 60 years old, corresponding to about 85% of cases.

Research indicates that the exacerbated expression of receptor tyrosine kinase and angiogenic growth factors are responsible for the deregulation of angiogenesis in cutaneous angiosarcoma. As for the location, primary cutaneous angiosarcoma occurs preferentially in photo-exposed skin while secondary cutaneous angiosarcoma usually occurs in areas that have previously undergone radiotherapy or with the presence of chronic lymphedema. Other studies associate cutaneous angiosarcoma with xeroderma pigmentosum, immunosuppression, and hemodialysis, due to its relationship with neovasculogenesis.

Early lesions present as ill-defined violaceous to bluish areas with hardened borders. <sup>7</sup> At this stage, the disease must be differentiated from hematoma, rosacea, lupus erythematosus, and infections such as erysipelas and cellulitis. <sup>7</sup>

The evaluation of vascular structures of skin lesions is applied to various fields, from tumor, inflammatory, and scalp lesions to the evaluation of nail fold capillaries in connective tissue diseases. <sup>8</sup> However, the assessment of color variations of lesions has been neglected. <sup>9</sup>

The dermoscopic findings of angiosarcoma are scarce, being described mainly in case reports. It presents varied shades of erythema, from pink-purple areas with a white or skin-colored central zone to a peripheral violaceous tone; a reddish homogeneous area with white lines; vapor-like regions with a white or skin-colored central area and a violaceous periphery; a pink to violaceous erythema with white peri-follicular zones; a homogeneous violaceous to the black area covered by a whitish veil; or a diffuse violaceous erythema with follicular plugs. 12

Rosette is a dermoscopic sign visible under polarized light, characterized by four white dots arranged like a 4-leaf clover. These structures can be found in melanocytic and nonmelanocytic lesions, and are not pathognomonic of any dermatosis. A series of 6,108 ex vivo dermatoscopies found rosettes in a variety of conditions such as scars (6.4%), dermatofibroma (6%), molluscum contagiosum (5.9%), squamous cell carcinoma (4.0%), basal cell carcinoma (1.7%), melanoma (1.4%), and nevi (0.7%). A recent description in the Brazilian literature identified rosettes in T-cell pseudolymphoma. A

The therapeutic modalities used to treat cutaneous angiosarcoma are surgery, radiotherapy, and chemotherapy.<sup>2</sup> However, it tends to metastasize to regional lymph nodes and lungs, usually after repeated surgical excisions of the primary tumor. <sup>16</sup> The prognosis is poor, with a five-year survival rate of 10% to 35%. <sup>17</sup>

#### **CASE REPORT**

A 62-year-old man, without comorbidities, presented a progressively growing violaceous tumor on the left temporal region (Figure 1) for two weeks, accompanied by pain and local edema, with no previous history of trauma. Dermoscopy revealed the presence of erythematous areas of varying tones,

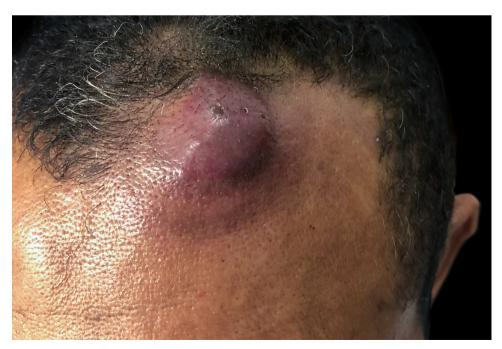

**FIGURE 1:** Figure 1: Violaceous tumor on the left temporal region

structures similar to pseudo-follicular openings and rosettes (Figure 2). The initial diagnostic hypotheses were cutaneous abscess, primary cutaneous T-cell lymphoma of the follicular center type, and angiosarcoma. Systemic antibiotic therapy was instituted, and after 14 days, there was a significant enlargement of the lesion (Figure 3), infiltration of the face and scalp, and areas of ulceration and bleeding.

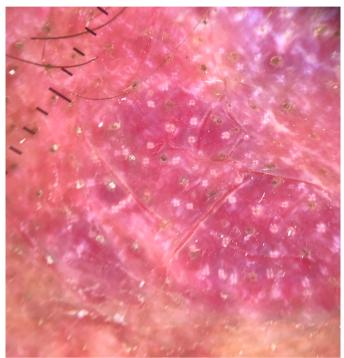

FIGURE 2: Erythematous areas of varying tones, structures similar to pseudo-follicular openings, and rosettes

Skull CT scan showed extracranial formation in the left frontal pole without intracranial invasion. Chest, abdomen, and CT scans were normal. Serologies for HIV, hepatitis B, C, and syphilis were negative. Histopathological examination of the incisional biopsy of the lesion showed the presence of irregularly shaped anastomosing vascular channels lined by atypical cells and also spindle-shaped and epithelioid cells with ample eosinophilic cytoplasm, nuclei with coarse chromatin, evident nucleolus, and frequent mitotic figures (Figure 4). Immunohistochemistry was positive for ERG (Figure 5) and CD31 (Figure 6) and negative for HHV-8, confirming the diagnosis of angiosarcoma.

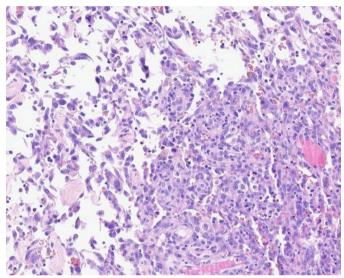

FIGURE 4: Histological sections demonstrate an infiltrative dermal neoplasm, formed by irregular anastomosed vascular channels lined with atypical endothelial cells. Cytomorphology is variable and may be polygonal, fusiform, epithelioid, or pleomorphic. Frequent mitotic figures are observed, many of them atypical

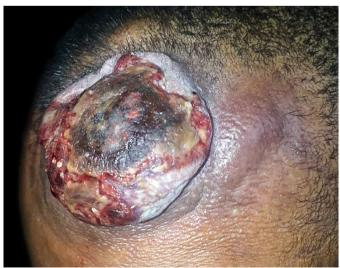

FIGURE 3: Friable violaceous tumor with central ulceration over an infiltrated area on the forehead

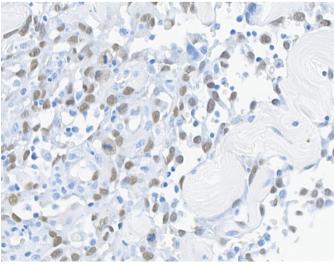

FIGURE 5: Positive immunohistochemistry for ERG

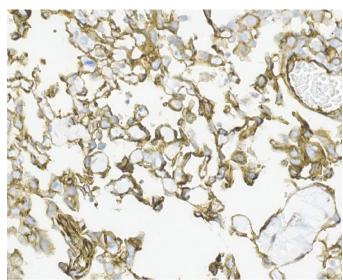

FIGURE 6: Positive Immunohistochemistry for CD31

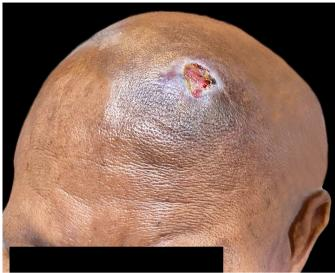

FIGURE 7: After 5 cycles of neoadjuvant chemotherapy with ifosfamide, doxorubicin, and granulocyte growth factor

The patient was referred to the oncology service, where he is currently undergoing neoadjuvant intravenous chemotherapy with ifosfamide 1.8 g/m², in 5 cycles, combined with doxorubicin 75 mg/m², every three weeks, associated with granulocyte growth factor (G-CSF) 300 mcg/day, subcutaneously, with a daily dose divided into five applications. After treatment, we observed a substantial improvement in the lesion (Figure 7).

#### CONCLUSION

The description of rosettes in an angiosarcoma is, to the best of our knowledge, a new dermoscopic finding. We believe that sharing this information with the scientific community can broaden the range of differential diagnoses of dermatological diseases characterized by the presence of rosettes at dermoscopy, thus enabling early diagnosis and treatment of angiosarcoma. •

#### **REFERENCES:**

- Bostancı S, Akay BN, Vural S, Ertop P, Heper AO. Hypopyon sign in dermatoscopy of cutaneous angiosarcoma. Australas J Dermatol. 2019;60(4):e366–8.
- Fleury LFF Jr, Sanches JÁ Jr. Sarcomas cutâneos primários. An Bras Dermatol. 2006;81(3):207–21.
- Ishida Y, Otsuka A, Kabashima K. Cutaneous angiosarcoma: Update on biology and latest treatment. Curr Opin Oncol. 2018;30(2):107–12.
- Cruvinel SS, Bizinoto VP, Côrtes NCN, Macedo AM, Pereira DMA, Duarte AR. Peculiarities of cutaneous angiosarcoma. Brazilian J Plast Sugery. 2020;35(1):129–32.
- Lyou Y, Barber E, Mehta R, Lee T, Goreal W, Parajuli R. Radiation Associated Angiosarcoma of the Breast: a case report and literature review.
   Case Rep Oncol. 2018;11(1):216–20.
- Ronchi A, Cozzolino I, Zito Marino F, Chiara A, Argenziano G, Moscarella E, et al. Primary and secondary cutaneous angiosarcoma: distinctive clinical, pathological and molecular features. Ann Diagn Pathol. 2020;48:151597.
- Lallas A, Moscarella E, Argenziano G, Longo C, Apalla Z, Ferrara G, et al. Dermoscopy of uncommon skin tumours. Australas J Dermatol. 2014;55(1):53–62.

- Oiso N, Kimura M, Kawada A. A dermoscopic figure of polymorphous atypical vessels with colour gradation. Metastatic cutaneous carcinoma into the lymphatic vessels. Acta Derm Venereol. 2011;91(6):737–8.
- Oiso N, Matsuda H, Kawada A. Various colour gradations as a dermatoscopic feature of cutaneous angiosarcoma of the scalpaj. Australas J Dermatol. 2013;54(1):36–8.
- Sanada T, Hata H, Sato K, Imafuku K, Kitamura S, Yanagi T, et al. Usefulness of dermoscopy in distinguishing benign lesions from angiosarcoma. Clin Exp Dermatol. 2017;42(6):676–8.
- Caldarola G, Fania, L, Cozzani E, Feliciani, C. Simone C. Dyshidrosiform pemphigoid: a welldefined clinical entity? Eur. J. Dermatol. 2011;21(1):112-3.
- 12. Minagawa, A, Koga H, Okuyama R. Vascular structure absence under dermoscopy in two cases of angiosarcoma on the scalp. In. J Dermatol. 2014;53(7):e350-2.

- González-Álvarez T, Armengot-Carbó M, Barreiro A, Alarcón I, Carrera C, García A, et al. Dermoscopic rosettes as a clue for pigmented incipient melanoma. Dermatol. 2014;228(1):31–3.
- Liebman TN, Rabinovitz HS, Dusza SW, Marghoob AA. White shiny structures: dermoscopic features revealed under polarized light. J Eur Acad Dermatol Venereol. 2012;26(12):1493–7.
- 15. Alves RG, Ogawa PM, Enokihara MMSS, Hirata SH. Rosetas em pseudolinfa de células T: um novo achado dermatoscópico. An Bras Dermatol. 2021;96:68–71.
- Wollina U, Hansel G, Schönlebe J, Averbeck M, Paasch U, Uhl J, et al. Cutaneous angiosarcoma is a rare aggressive malignant vascular tumour of the skin. J Eur Acad Dermatol Venereol. 2011;25(8):964–8.
- 17. Perrot JL, Habougit C, Biron Schneider AC, Couzan C, Tognetti L, Rubegni P, et al. Role of reflectance confocal microscopy and HD ultrasound in the diagnosis of cutaneous angiosarcoma of the breast. Ann Dermatol Venereol. 2019;146(5):410–3.

#### **AUTHORS' CONTRIBUTION:**

Larissa Daniele Machado Góes D ORCID 0000-0003-4140-3247

Approval of the final version of the manuscript; study design and planning; preparation and writing of the manuscript; data collection, analysis and interpretation; active participation in research orientation; intellectual participation in propaedeutic and/or therapeutic conduct of studied cases; critical literature review; critical revision of the manuscript.

José Genival Alves de Macedo Júnior DORCID 0000-0001-7887-3723

Approval of the final version of the manuscript; preparation and writing of the manuscript; data collection, analysis, and interpretation; active participation in research orientation; critical literature review.

Manoel Benjamin de Almeida Barbosa Decido 0000-0003-4283-4743

Approval of the final version of the manuscript; preparation and writing of the manuscript; active participation in research orientation; intellectual participation in propaedeutic and/or therapeutic conduct of studied cases; critical revision of the manuscript.

**Tayenne da Silva Gomes** D ORCID 0000-0003-3379-6028

Approval of the final version of the manuscript; study design and planning; preparation and writing of the manuscript; data collection, analysis and interpretation; active participation in research orientation; intellectual participation in propaedeutic and/or therapeutic conduct of studied cases; critical literature review.

Lisandro Ferreira Lopes D ORCID 0000-0003-2873-4332

Approval of the final version of the manuscript; study design and planning; preparation and writing of the manuscript; data collection, analysis and interpretation; active participation in research orientation; intellectual participation in propaedeutic and/or therapeutic conduct of studied cases; critical literature review; critical revision of the manuscript.